Volume 51 (1): Spring, 2005

scientific

## Necrotizing sialometaplasia: an important diagnosis – review of the literature and spectrum of clinical presentation

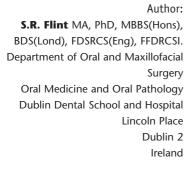

Correspondence to: **Dr S.R. Flint**Tel: +353-1-6127200

Email: stephen.flint@dental.tcd.ie



